

© Wydawnictwo UR 2019 ISSN 2544-1361 (online); ISSN 2544-2406 doi: 10.15584/ejcem.2019.2.13

CASUISTIC PAPER

Danuta Mazur ^{1(ABCDFG)}, Janusz Romanek ^{1(ABCDG)}, Rafał Filip ⁽¹⁾ ^{2,3(BCG)}, Andrzej Przybylski ⁽¹⁾ ^{1,3(ABCDFG)}

Acute pulmonary hypertension as a symptom of Bard's syndrome and pulmonary lymphangitis carcinomatosa – rare manifestation of malignant gastric cancer

¹Clinic of Cardiology, Clinic Regional Hospital No 2 in Rzeszów, Rzeszów, Poland ²Clinic of Gastroenterology, Clinic Regional Hospital No 2 in Rzeszów, Rzeszów, Poland ³Rzeszow University, Faculty of Medicine, Rzeszów, Poland

ABSTRACT

Introduction. Acute pulmonary hypertension leading to right ventricular failure and circulatory collapse is usually caused by a pulmonary embolism. However, in extremely rare cases, similar clinical manifestations can be related to another diseases, such as lymphangitis carcinomatosa.

Aim. The purpose of this paper is to report on the case of a 29-year-old male patient presented with rapidly progressing dyspnoea.

Description of the case. The diagnosis of pulmonary embolism was made on the basis of echocardiographic signs of pulmonary hypertension and right ventricular (RV) dilatation, and the recommended therapy was introduced. On the suspicion of bronchopneumonia, antibiotics and steroids were applied. However, the previously stated diagnosis of pulmonary embolism was not confirmed by the angio-CT scan, which showed small diffusive lung parenchyma intra-biliary nodules (ground glass opacity) with the peripheral appearance of a tree-in-bud sign. Consecutive CT of pelvis and abdomen along with endoscopy revealed a metastatic gastric cancer with the presence of lymphangitis carcinomatosa and miliary dissemination to the lungs. The presence of pulmonary metastases in the course of disseminated gastric cancer is known in literature as Bard's syndrome. **Conclusion**. Extrapulmonary malignancies, particularly gastric cancer, should be taken into consideration in differential diagnosis in patients with an acute right ventricular failure and nonspecific lesions in the respiratory system. **Keywords.** Bard's syndrome, malignant gastric cancer, pulmonary hypertension

Corresponding author: Danuta Mazur, e-mail: mazur.danuta@gmail.com

Participation of co-authors: A – Author of the concept and objectives of paper; B – collection of data; C – implementation of research; D – elaborate, analysis and interpretation of data; E – statistical analysis; F – preparation of a manuscript; G – working out the literature; H – obtaining funds

Received: 7.03.2019 | Accepted: 28.03.2019 Publication date: June 2019

Mazur D, Romanek J, Filip R, Przybylski A. Acute pulmonary hypertension as a symptom of Bard's syndrome and pulmonary lymphangitis carcinomatosa – rare manifestation of malignant gastric cancer. Eur J Clin Exp Med. 2019;17(2):179–183. doi: 10.15584/ ejcem.2019.2.13 Acute right ventricular (RV) failure can be defined, as a rapidly progressive syndrome with a systemic congestion, resulting from an impaired RV filling, and/or reduced RV flow output.^{1,2} Most often, it is associated with increased RV afterload, or preload and consequently RV chamber dilatation, and tricuspid regurgitation.^{3,4} The most common causes of acute RV failure are: acute left ventricular failure, right ventricular ischaemia, acute pulmonary embolism, and exacerbation of chronic lung disease.¹ Described pathology is observed in 3% to 9% of acute heart failure admissions, and in-hospital mortality of patients with acute RV failure; ranges from 5 to 17%.¹

According to Global Cancer Statistics 2018: GLO-BOCAN stomach cancer remains an important cancer worldwide: is the fifth most frequently diagnosed cancer, and the third leading cause of cancer death.⁵ Distant metastases of this tumor are located in lungs twice more frequently among males.⁵ Military metastases of adenocarcinoma of the stomach, called also as Bard's syndrome, were described by Samson et al. at 1962.⁶ Apart from single, or multiple tumors in the parenchyma of the lungs, metastatic lesions may manifest themselves as the lymphangitis carcinomatosa, and the pleuritis carcinomatosa.⁷ These kinds of metastases of gastric cancer share the feature, that the symptoms in the respiratory system dominate over the symptoms in the alimentary tract.⁷

Description of the case

A 29-year-old patient without past comorbidities, was admitted to the Emergency Unit (EU) with dyspnoea, dry cough, shortness of breath, and reduced exercise tolerance. Such complaints occurred three weeks ago and increased over two days.

Examination revealed: pallor, tachycardia (110 bpm), tachypnoea (breathing rate average 30/min) with oxygen saturation of 92% and BP 110/70mmHg. The respiratory examination provided evidence of crackles at the base of both lungs. The ECG record was normal. The laboratory tests revealed significant D-dimer elevation with slightly increased level of troponin and CRP (Table 1). Symptomatic treatment was introduced: hydrocortisone i.v., fenoterol and ipratropium in nebulisation, without improvement of patient's condition.

Due to D-dimer increment transthoracic echocardiography (TTE) was performed. The following abnormalities occurred: right ventricle overload (RVd=34mm) RV>LV, ACT on the pulmonary valve 78 m/s and TRPG 35mmHg, with moderate tricuspid valve regurgitation (VC=5mm), TAPSE 18mm. According to the 2014 ESC Guidelines, on the diagnosis and management of acute pulmonary embolism, the CT angiography of pulmonary arteries was requested. Meanwhile, the patient had been admitted to the Intensive Care Unit of Cardiology Department with preliminary diagnosis of not high-risk pulmonary embolism, and echocardiographic symptoms of acute pulmonary hypertension.

The CT angiography of pulmonary arteries revealed widening of the pulmonary trunk (approx. 28.5 mm), and arteries (left-23 and right-22mm). Narrow contrast deficits were observed only in more peripheral pulmonary arteries at the level of the lower lobes.

Furthermore, the results of the CT scan presented diffused, small intralobular nodules (ground glass opacity) in lung parenchyma with the peripheral appearance of a tree-in-bud sign. The presence of nonspecific findings in the lower lobes, directed differential diagnosis of allergic alveolitis, interstitial disease, or others. The notes included also several abnormalities such as: the slightly enlarged lymph nodes in the lung cavities, enlarged sub-nodal nodes, the right lower lobe bronchus and lymph nodes in the mesenteric fat tissue, up to 15 mm.

The treatment was enriched by low molecular weight heparin injections in therapeutic doses, fluids and supplemental oxygen with a slight improvement of patient's condition.

The imaging examination with ultrasonography of lower limbs veins, thyroid gland and abdomen was established. Following pathological findings were described: asymmetrical widening of gastric antrum, cervical lymphadenopathy, a small normoechogenic tumor in the left lobe of the thyroid. It needs to be mentioned: viral markers, including HIV, HBV and HCV, EBV, cytomegaloviruses, were non-reactive for serology. Other scans appeared to be negative for atypical infections such as: *Mycoplasma pneumoniae*, *Chlamydophilia pneumoniae*, and *Legionella pneumophilia*. In addition to that, blood and sputum cultures, cancer markers as CA 125, CA19-9, were negative as well.

Other, more relevant laboratory tests results, are presented in the Table 1.

Table	 Laboratory 	/ results	of patient
-------	--------------------------------	-----------	------------

,	•	
	At the day	Fifth day
	of admission	of hospitalization
CRP mg/l [0.0-5.0]	29.3	17.6
WBC 10^3/µl [4.00–11.00]	8.23	14.6
D-DIMER ng/ml [0–500]	14300	3795
NT-proBNP pg/ml [0–125]	409	5444
TNThs pq/ml [3.0–1.4]	90.32	31.01

The patient's condition improved slightly after the symptomatic treatment composed of inhaled bronchodilators, intravenous steroids, diuretics. Moreover, wide spectrum antibiotics were administered intravenously. On the fourth day of hospitalization, the patient's condition deteriorated, and sudden respiratory and cardiac arrest occurred. Resuscitation activities (CPR) were successful. Full consciousness returned however symptoms of hypoxemia (oxygen saturation up to 70%), and tachycardia (150/bpm) remained.

The TTE presented significant right-sided ventricular overload, with features of severe pulmonary hypertension, and tricuspid valve gradient up to 90mmHg (Fig. 1, 2).

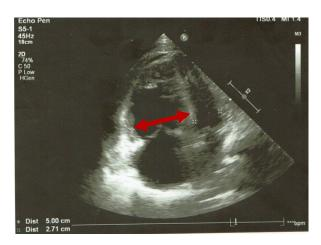

Fig. 1. Right ventricular dilatation with McConnel sign

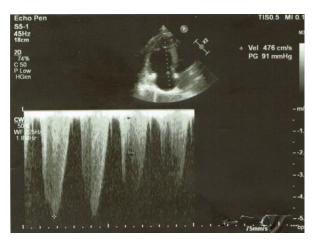

Fig. 2. Tricuspid regurgitation peak gradient (TRPG) 90mmHg

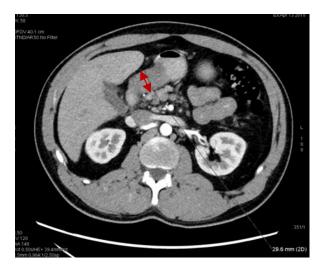

Fig. 3. Circular infiltration of gastric antrum

Repeated chest angiography revealed widening of the pulmonary trunk up to 31mm, without central or peripheral embolization.

Further diagnostic process, enriched by abdomen and pelvis contrast CT, confirmed pathological findings in the area of the gastric antrum (Fig. 3).

The diffused lymphangitis was found in the following areas: the antrum (18mm), pylorus (15mm), lesser curvature of the stomach, hepatic hilum, mesentery, near the celiac trunk and aorta (13mm).

Gastroscopy uncovered gastric mucosa infiltrations in the area of greater curvature of stomach. Histopathologic study of preantral part of stomach demonstrated poorly cohesive carcinoma, with inclusion of signet ring cell carcinoma. (Fig. 4)

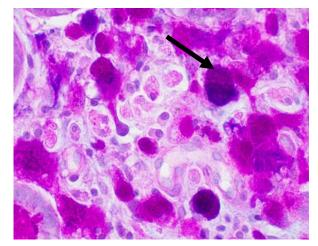

Fig. 4. Signet-ring carcinoma cell – laterally displaced nucleus by a cytoplasmic vacuole. Alcian blue staining.

On the sixth day of hospitalization, a respiratory and a cardiac arrest occurred. The resuscitation was unsuccessful.

The diagnosis was established based on the clinical presentation and investigations.

The cause of the death was cardiogenic shock due to acute RV failure, as a consequence of poorly differentiated carcinoma of the stomach with diffuse pulmonary metastasis, and lymphangitic carcinomatosis.

Discussion

The term pulmonary lymphangitic carcinomatosis (PLC) was first coined by Troisier in 1873 to describe a condition of diffuse infiltration of the lymphatics of both the lungs by malignant cells.⁸ The analysis of literature data performed by Bhattacharya et al. relates to such condition with greater predilection for males (60:40), and has a greater propensity to younger population.^{8,9} The most common locations of the primary tumor are: lungs, breasts, pancreas, stomach and prostate.^{8,10} Li Zhuang explains the pathologic features of PLC as a consequence of primary liver cancer.¹¹ Patho-

physiologically, cancer in the mediastinal and pulmonary hilar lymph nodes may obstruct lymphatic drainage, resulting in retrograde migration of cancer cells into terminal lung tissues via lymphatic vessels, or anterograde migration of cancer cells in the pleura into the pulmonary hilar lymph nodes through intrapulmonary lymph vessels.^{11,12}

Poorly differentiated adenocarcinomas, and signet-ring cell carcinomas found in the intra hist-pat study, were classified as "undifferentiated histological types", according to the Japanese classification of gastric carcinoma.¹³ Such malignancy with invasion into deep penetration into the submucosa, lymphatics or venules is associated with an increased risk of nodal metastases.¹³ Signet ring histology is an independent predictor of poor prognosis in gastric adenocarcinoma.^{6,14}

Interstitial lung disease (ILD) encompasses a large, and diverse group of pathological conditions that share similar clinical, radiological and pathological manifestations with different aetiologies.¹⁵ Results of CT scans, described as the ground glass with a tree-in-bud sign, can be interpreted as: intensive inflammation various in degree, and fibrosis of an interstitial tissue of the lungs or very rarely miliary neoplastic pulmonary metastases.⁷

On the microscopic level, such metastases are characterized by the presence of single neoplastic cells or their clusters in the lumen of blood and lymphatic vessels of the lungs sometimes accompanied by thrombi consisting of thrombin and platelets.⁷ Pathophysiological lesions lead to constriction of the vessels lumen, thus leading to perfusion disorders of the large area of the lungs with further disorders of the perfusion to ventilation ratio.⁷

In the presented case, narrow contrast deficits were observed only in more peripheral pulmonary arteries in CT scan on the day of admission. The second CT scan did not reveal microembolisms. Moreover, discovered significant decrease of D-dimer, probably, was a result of the heparin treatment, but it was not associated with a clinical improvement.

According to Murry et al. disseminated pulmonary tumor embolism should be suspected in a patient with cancer who has dyspnoea, hypoxemia, and unexplained PH, and is a common autopsy finding in patients with cancer, but it is rarely diagnosed premortem.¹⁶ Contrast-enhanced CT, and pulmonary angiography are not helpful to detect microembolisms, and their negative predictive value is low.¹⁶ In order to confirm the diagnosis of microscopic pulmonary tumor embolism, tissue must be obtained by either open-lung or transbronchial lung biopsy.¹⁷

Such a method was refused due to terminal condition of the patient. However, based on the progression of the disease and the described results of the imaging, reference can be made to those with a related course. Treatment of low-density heparin was included due to primary suspicion of pulmonary embolism based on radiological, and echocardiographic examination. Dexamethasone, and antibiotics were added as the treatment method of systemic connective tissue disease and bronchopneumonia. Thus, surgical treatment remains the treatment of choice for early stage signet ring carciomas.¹⁸

Currently, there are no proven effective treatment strategies for PLC.⁹ Based on recent studies chemotherapy with a regimen of oxaliplatin, leucovorin and 5-fluorouracil, did not lead to life extension in the case described by Gilchrist et al.¹⁹ Despite that, there are case reports of platinum-based chemotherapy leading to transient remission.²⁰

Patients with PLC included in the study of Densteed et al. (six patients with an average age 26 and primary gastric tumor), had a mean survival time of 22 days after their first admission to hospital.¹⁹

Conclusion

Poorly differentiated cancer is believed to show poor prognosis and aggressive behavior. Presented manifestation of malignant gastric cancer with abrupt progression, RV failure with symptoms of pulmonary hypertension, can be a consequence of respiratory and lymphatic systems affection by metastases.

Treatment options in high severity are limited and not associated with life extension.

Followed conclusions can be made after analysis of similar, described in literature cases, associated with the microembolisms or pulmonary lymphangitis carcinomatosa or heterogenous lung metastases.

Finally, extrapulmonary malignancies should be considered in patients with symptoms of acute right ventricular failure and nonspecific lesions in the respiratory system.

References

- Harjola VP, Mebazaa A, Celutkien J, et al. Contemporary management of acute right ventricular failure: a statement from the Heart Failure Association and the Working Group on Pulmonary Circulation and Right Ventricular Function of the European Society of Cardiology. *Eur J Heart Fail.* 2016;18(3):226-241.
- Konstantinides S, Torbicki A, Agnelli G, et al. 2014 ESC Guidelines on the diagnosis and management of acute pulmonary embolism. *Eur Heart J.* 2014;35(43):3033-69;3069a--3069k.
- Galie N, Humbert M, Vachieryc J-L, et al. 2015 ESC/ERS Guidelines for the diagnosis and treatment of pulmonary hypertension. *European Heart Journal*. 2016;37,67–119.
- Grünig E, Peacock A.J. Imaging the heart in pulmonary hypertension: an update. *Eur Respir Rev.* 2015;24(138):653-664.

- Bray F, Ferlay J, Soerjomataram I, et al. Global cancer statistics 2018: GLOBOCAN estimates of incidence and mortality worldwide for 36 cancers in 185 countries. *Ca Cancer J Clin.* 2018;68:394-424.
- Samson M, Vachon M, Brochu J, Tremblay P. Bard's syndrome. Pulmonary miliary carcinomatosis secondary to a gastric neoplasm. *Laval Med.* 1962;33:106-110.
- Zieliński M, Ochman M, Głowacki J, Kozielski J. Pulmonary lesions in the course of gastric cancer--two cases of Bard's syndrome. *Pneumonol Alergol Pol.* 2016;84(1):33-37.
- 8. Bruce DM, Heys SD, Eremin O. Lymphangitis carcinomatosa: a literature review. *J R Coll Surg Edinb*. 1996;41(1):7-13.
- Bhattacharya PK, Khonglah JY, Roy A, Subrahmanya MV. A rare case of pulmonary lymphangitic carcinomatosis in a young adult with carcinoma stomach. *J Clin Diagn*. 2017;8:OD07-OD09.
- Witczak A, Prystupa A, Zamecka MO, Bilan A, Krupski W, Mosiewicz J. Pulmonary lymphangitic carcinomatosis in the course of gastric cancer-Case report. *Journal of Pre-Clinical and Clinical Research*. 2014;8(2):116-119.
- 11. Zhuang L, Liu X, Hu C, et al. Pulmonary lymphangitic carcinomatosis in liver carcinoma: a rare case report and literature. *World Journal of Surgical Oncology*. 2014;12:66.
- Moubax K, Wuyts W, Vandecaveye V, Prenen H. Pulmonary lymphangitic carcinomatosis as a primary manifestation of gastric carcinoma in a young adult: a case report and review of the literature. *BMC Research Notes*. 2012;5:638.

- Gotoda T, Yanagisawa A, Sasako M, et al. Incidence of lymph node metastasis from early gastric cancer: estimation with a large number of cases at two large centers. *Gastric Cancer.* 2000;3:219-225.
- Piessen G, Messager M, Leteurtre E, Jean-Pierre T, Mariette C. Signet ring cell histology is an independent predictor of poor prognosis in gastric adenocarcinoma regardless of tumoral clinical presentation. *Ann Surg.* 2009;250(6):878-887.
- Bagnato G, Harari S. Cellular interactions in the pathogenesis of interstitial lung diseases. *Eur Respir Rev.* 2015;24:102-114.
- Mury C, Schneider AG, Nobile A, Rotman S, Liaudet L. Acute pulmonary hypertension caused by tumor embolism: a report of two cases. *Pulm Circ.* 2015;5(3):577-579.
- Schriner R, Ryu J, Edwards W. Microscopic Pulmonary Tumor Embolism Causing Subacute Cor Pulmonale: A Difficult Antemortem Diagnosis. *Mayo Clin Proc.* 1991;66:143-148.
- Hyung Kang S, Seok Kim J, Seok Moon H, et al. Signet ring cell carcinoma of early gastric cancer, is endoscopic treatment really risky? *Medicine Baltimore*. 2017;96(33):e7532.
- Gilchrist F.J, Alton H, Brundler M.A, Edwards L, Plunkett, S.A. Pulmonary lymphangitic carcinomatosis presenting as severe interstitial lung disease in a 15-year-old female. *Eur Respir Rev.* 2011;20(121):208-210.
- Kikuchi N, Shiozawa T, Ishii Y, et al. A patient with pulmonary lymphangitic carcinomatosis successfully treated with TS-1 and cisplatin. *Intern Med.* 2007;46:491-494.